

श्रीमान् चिकित्साधिकारी सीएचसी विन्ध्याचल महोदय

जनपद मीरजापुर

महोदय,

NCR नं० 104 115-2, 352 B113  
आप के पास मु०अ०सं० ~~मर~~ धारा ~~मर~~ से सम्बन्धित  
मजरुब/अभि० श्रीदत्ता शैली पिता/पुत्र/पत्नी प्रमोद शैली नि० जोडल  
स्त्री/पुत्र थाना विन्ध्याचल जनपद मीरजापुर उम्र 30 वर्ष को वास्ते डाकटरी  
परीक्षण हेतु भेजा जा रहा है।

अतः आपसे अनुरोध है कि मजरुब उपरोक्त की शरीर पर आयी चोटों का डाकटरी परीक्षण  
करके परीक्षण रिपोर्ट से अवगत कराने की कृपा करें।

द्वारा P.R.O.M. हीरायती

चोट विटपट-चोट लाल हाथ पर चोट

  
14/19/24

थाना विन्ध्याचल  
जनपद मीरजापुर

Examined to madhura naraya w/o proved naraya ag  
 30 years old. R/O Endran saipati P/O Kalana P/S  
 Distric Mirzapur on dated 14-09-24 at 11:25 AM.  
 M/I - Black hole on right side chick.

R/B - PRD Hirawati

- Injury -
- ① 3 cm x 0.5 cm CW at the right eyebrow.
  - ② CW at the left side in the index finger.
  - ③ abrasion at the right side shoulder.
  - ④ cut at the back side and abrasion.

Opinion - All injury are simple nature blunt by ho  
 duration about 3 hours.



R/I. Madhura Naraya  
 14/09/24  
 P/S Mirzapur

Dr. P. Singh

Signature of Dr. P. Singh

2/

## CT SCAN CENTRE सीटी स्कैन केंद्र

निःशुल्क नैदानिक सेवाएं | FREE DIAGNOSTIC SERVICES

युवा सशस्त्र बल के अधीन है, अखिल भारत के माध्यम से कार्यान्वित

UNDER THE AEGIS OF UP GOVT. IMPLEMENTED THROUGH IIT

Dr. Akshay Bhalsingh  
 CONSULTANT RADIOLOGIST  
 MBBS, DNB, DMRD (RADIO DIAGNOSIS)  
 Reg No : 2012/08/2290

# CT SCAN CENTRE सीटी स्कैन केंद्र

निःशुल्क नैदानिक सेवाएं | FREE DIAGNOSTIC SERVICES

यूजी सरकार के अंतर्गत एन. टी. एन. के अंतर्गत सेवाएं

UNDER THE AEGIS OF U.P. GOVT. IMPLEMENTED THROUGH HLL

Patient ID	HLLPG2750	Accession Number	HLLPGA2915
Patient Name	Ms. MAHIMA MAURYA	Age / Sex	029Years / F
Study Date & Time	20-Sep-2024 / 09:45	Report Date / Time	20-Sept-2024 / 09:45
Referred BY	Dr KK Singh	Reported BY	Dr.Akshay Bhalsingh

## RADIOLOGY REPORT

### EXAM:CT SCAN OF THE BRAIN

#### FINDINGS:

The visualized brain parenchyma shows normal appearance. No focal parenchymal abnormalities are demonstrated. Gray-white matter differentiation is maintained. The midline structures are not deviated.

The brainstem and cerebellum are unremarkable. No acute infarct or bleed is seen.

No intraaxial or extraaxial hematoma is seen.

Ventricles, cisterns and cortical sulcal spaces appear normal.

Visualised bones appear normal

The visualized intraorbital contents show no definite abnormality.

#### IMPRESSION:

- No significant intracranial abnormality is seen.**

*Disclaimer: Clinicopathological correlation is must before initiation any treatment on basis of imaging reports. If there is any clinical discrepancy, this investigation may be repeated or reassessed. Patient identification in online reporting is not established, so in no way this report can be utilized for any medico-legal purpose.*



UHID: 20240207893

Tej Bahadur Sapru Hospital  
Stanley Road Allahabad Uttar Pradesh

CONSULTING ROOM NO :15 A, TOKEN NO : 117  
Clinic Neuru Surgery opd  
Days:MON,TUE,WED,THU,FRI,SAT

OUT PATIENT RECORD

Name : MAHIMA MURYA  
Department : Neuru Surgery  
Dept No. : 2024/083/0008570  
Date of Registration : 20-09-2024 01:06:04 PM  
Unit: : UNIT-1  
Age : 28Y  
Billing Type : General  
Mobile No : \*\*\*\*\*433  
Address : NA, PRAYAGRAJ, UTTAR PRADESH, INDIA  
Patient Type:NON MLC

डा० राजेश कुमार  
M.S. (Surg) M.Ch. (Neuro)  
मस्तिष्क, रीढ़ व हड्डी रोग विशेषज्ञ  
बसिष्ठ न्यूरोसर्जन्स इलाहाबाद  
Mob. 9415474137



186  
20/9/24

(muryamahima2091996@abdm)  
Fee : 1.00  
Sex : Female  
C/O  
Occupation : OTHER  
Prepared by:Ms. Chhaya Mishra

Date and Time of initial assessment :

Clinical History :

Examination Findings :

Investigation :

Diagnosis :

Treatment :

Follow-up advice :

→ Almost n  
Cap Dog 1w bA  
→ Dicleh sy  
sch Timecumy  
→ A BM

Doctor's Name  
Signature / Date



UHID: 20240205709

Tej Bahadur Sapru Hospital  
Stanley Road Allahabad Uttar Pradesh

CONSULTING ROOM NO : 34, 35, 36, 37, TOKEN NO : 62  
Clinic Orthopaedics OPD  
Days: MON, TUE, WED, THU, FRI, SAT

OUT PATIENT RECORD

Name : MAHIMA  
 Department : Orthopaedics  
 Dept No. : 2024/056/0038088  
 Date of Registration : 19-09-2024 08:59:05 AM  
 Unit : ORTHOPAEDICS UNIT-1  
 Age : 36Y  
 Billing Type : General  
 Mobile No :  
 Address : J. PRAYAGRAJ, UTTAR PRADESH, INDIA  
 Patient Type: NON MLC

Fee : 1.00  
 Sex : Female  
 W/O J  
 Occupation : OTHER  
 Prepared by: Mr. Hari Shankar Shukla

Date and Time of initial assessment: 19/09/24 8:59 AM

Clinical History : Spinal cord injury & @ L5/S1 fracture

Examination Findings :  
 Neck flexion  
 Contusion nuchal  
 - No tenderness  
 - No tingling numbness

Investigation :  
 X-ray @ L5/S1

Diagnosis :  
 Fracture @ L5/S1

Treatment :  
 S. Tab Amoxiclav 620 mg

Follow-up advice :  
 P. 1 month  
 1571

Doctor's Name: [Signature]  
 Signature: [Signature]  
 Date: 19/09/24

Ref to Neurosurgeon  
1571

34  
 Dhond Ar  
 20-09-2024

Call  
 Advise  
 MB

MAHIMA/UHID20240205709/36 years/F/20-Sep-2024

MAHIMA/UHID20240205709/36 years/F/20-Sep-2024



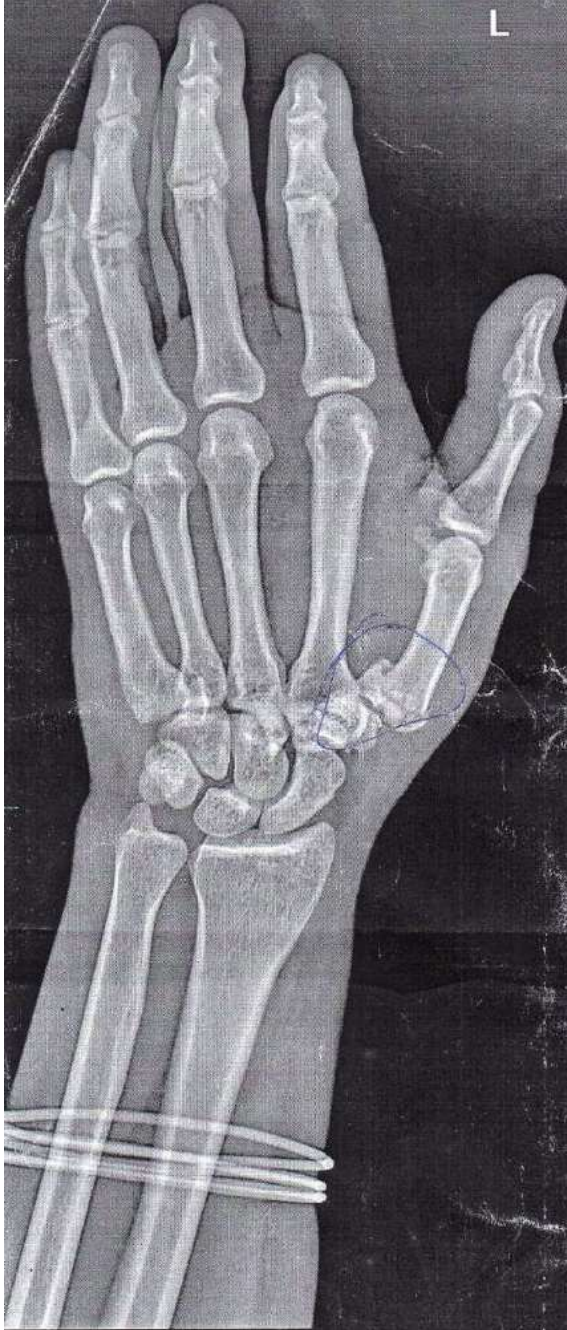

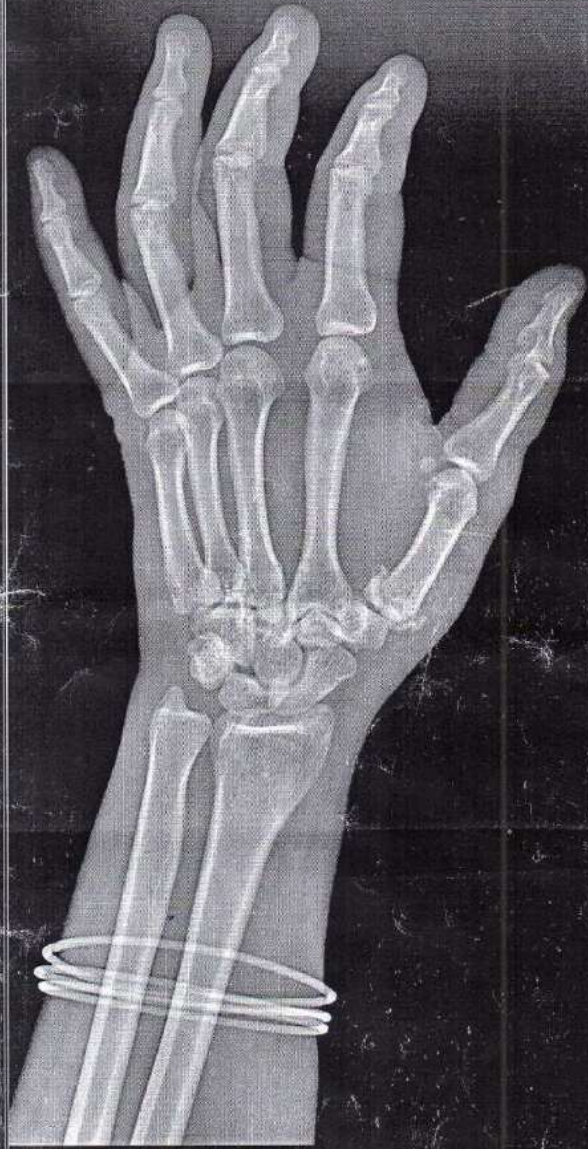

T B SAPRU HOSPITAL PRAYAGRAJ UP

T B SAPRU HOSPITAL PRAYAGRAJ UP

